Size measurement in liver allocation

(October 2021)

For adults: The Right liver lobe is the anatomical determining factor.

- Anterio-posterior diameter and transverse diameter of the right lobe

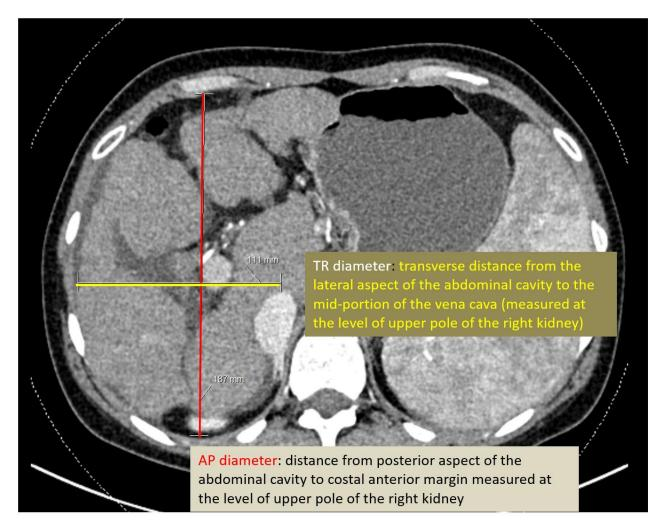

For paediatric transplantation (S2+3)

- Thickness and length of S2+3



